## Pelviureteric junction obstruction

Incidence unknown - often silent

Male > females

Left > right

Peak presentation 20-40yrs

Aetiology

Controversial - has been a/w intrinsic and extrinsic causes:

(i) Intrinsic

Functional stricture Impaired peristalsis due to

**aperistaltic segment**. Normal circular fibres replaced by longitudinal muscle or

fibrous tissue

Tortuosity and kinking previously thought to be a cause of ureteric obstruction: however now believed to be 2' to intrinsic stricture

Anatomical stricture

Congenital Less common vs. functional. Abnormal

musculature with high collagen content on

ΕM

Traumatic 2' to stone or previous ureteroscopy

(ii) Extrinsic

**Crossing vessel** 40% patients with PUJO cf. 20%

normal population. Probably coincident to intrinsic lesion (Lawler 2005), although Keeley reported improved function in patients with division of vessels alone

(1996)

External cause RPF, sarcoma, lymphoma etc.

Presentation (in adulthood)

Asymptomatic

Loin pain

Haematuria

UTI/pyonephrosis

Dietl's crisis

Severe loin pain a/w decompensation of PUJO, often after fluid load

Hypertension

Renal impairment

#### Diagnosis

Ultrasound

IVU +/- diuretics

CT urogram

3D planning extremely helpful, esp for lap and minimally invasive approaches

Diuretic renogram

May be F-15, F0 or F+15

< 15% function on affected side indicates non-salvageability

Value of F-15 emphasised by English et al 1987

## Whitaker study (1973)

Rarely performed

Invasive requiring nephrostomy

Catheter and infusion at 10ml/min into renal pelvis

Pressure\* < 15cm unobstructed

15-22cm equivocal

> 22cm obstructed

Particularly valuable in patients with very large hydronephrosis or those with severe renal impairment – avoids reliance on GFR for excretion

#### **Management**

Indications for intervention

**Symptoms** 

Overall renal impairment

Progressive deterioration of affected unit

Recurrent UTI

Development of calculi

?New-onset hypertension

# (i) Conservative Mx

Legitimate in the elderly and in asymptomatic patients without renal impairment, UTI, calculi or hypertension

Natural history unknown – must explain (and document) the theoretical risk of life-threatening pyonephrosis

#### (ii) Open pyeloplasty

# Open pyeloplasty (usually dismembered) gold standard

Dismembered preferable as allows complete excision of the affected ureteric segment, easy reduction pyeloplasty and transposition anteriorly – only method recommended for crossing vessels Dismembered pyeloplasty a/w 95% resolution of symptoms and 91% patency on IVU (probably higher on diuretic renography) Multiple different techniques reported (see appendix)

Anderson-Hynes dismembered

standard approach

Culp-deWeerd large renal pelvis
Foley V-Y plasty high insertion of PUJ
Fenzerplasty Heineke-Miculicz

Irrespective of technique, similar surgical principles

Good tissue handling Prevention of ischaemia Tension-free anastomosis

Watertight

Funnel-shaped anastomosis

Dependent drainage

#### (iii) Laparoscopic pyeloplasty

First performed by Schuessler 1993

<sup>\*</sup> Renal pressure minus bladder pressure

Equivalent success rates to open pyeloplasty with reduced morbidity, blood loss, inpatient stay and recovery

4 techniques reported

Standard transperitoneal

Anterior extraperitoneal

Retroperitoneal

Robotic

NB. For all patients important to confirm diagnosis by performing cystoscopy and RPG prior to placement in lateral decubitus position

Outcome >90% success rates on follow-up

70% of failures successfully Rx with endoscopic

procedures

## (iv) Endoscopic management

Originally described by Ramsay in 1984

Multiple techniques

Retrograde

Accusize balloon

Laser endopyelotomy

Percutaneous antegrade laser endopyelotomy

Good for concomitant pelvicalyceal stones and short

stricture

Must confirm diagnosis by prior cystoscopy and RPG

before turning into lateral decubitus position

May have a role in some patients

Contraindications

Long stricture > 2cm

Active infection

Untreated coagulopathy

Minimally invasive; a/w shorter IP stay and recovery

Overall outcomes do not approach those of open surgery: **67% long-term patency rates**; **most recurrences within 2.5 yrs** (Albani 2004)

Outcome worse in patients with crossing vessel (make incision

posterolaterally)

#### **Appendix**

## Antegrade endopyelotomy – technical consideraions

Posterior mid-pole or superior-lateral calyx

Wire across PUJ

Lateral incision devoid of crossing vessels

JJ stent insertion

Nephrostomy or tubeless depending on surgeon's preference and degree of bleeding at time of PCNL

Outcome – overall 67-73% long-term success (slightly higher reported in US centres). Outcomes only ~50% in those with combination of crossing vessel and moderate hydronephrosis. No difference for primary or secondary procedures.

## Cautery ballon wire endopyelotomy

Accusize

Allows endopyelotomy under standard urology set-up

Thus performed under flouro; no direct visualisation

Contraindications

Long stricture

**Stones** 

Bleeding diathesis

Crossing vessels may be injured if cutting wire strays from a lateral attitude, and may impair outcome

Only 32-63% success rate in contemporary series

#### Optical retrograde endopyelotomy

Cold knife, cutting diathery or laser incision

Contraindications as above

?pre-op stenting

Drainage of renal pelvis

Semi-rigid URS with 200um or 365um laser fibre

Posterolateral incision

Outcome 75% patency rates at 5 years

#### Dismembered pyeloplasty

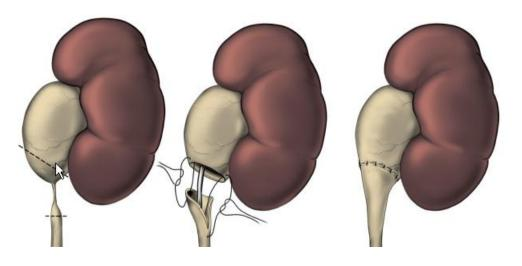

## Foley VY plasty

Good for high insertion of PUJ

The base of the V is positioned on the dependent, medial aspect of the ipsilateral renal pelvis and the apex at the UPJ. The incision from the apex of the flap is along the lateral border of the ureter.

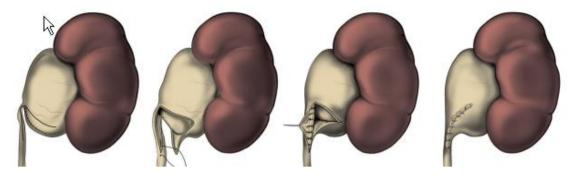

# Culp-deWeerd pyeloplasty

Spiral flap useful for patients with large extrarenal pelvis and already dependent ureter

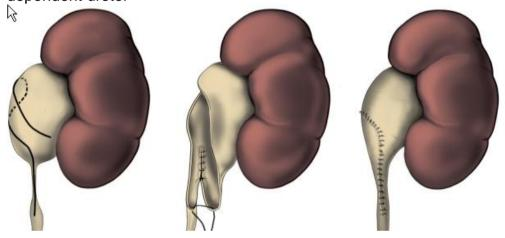

## Other techniques

- (i) Scardino-Thompson pyeloplasty
  - Box-shaped pelvis with dependent ureter uncommon
- (ii) Davis intubated ureterostomy

Long ureteric stricture

Presumably failed ureteric dilatation

Nephrostomy drainage

Culp flap with 'open' incised ureter below

Allowed to heal by secondary intention

(iii) Ureterocalycostomy

# Davis intubated ureterotomy

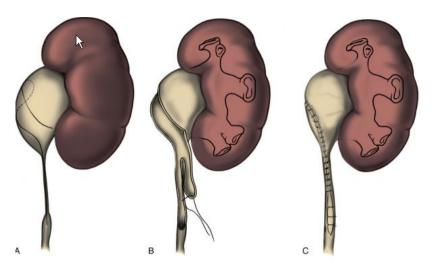

Figure 38-17. A, intubated ureterotomy may be of value when a UPJ obstruction is associated with extremely long or multiple ureteral strictures. A spiral flap is outlined and developed as described in Figure 38-15. The ureterotomy incision will be carried completely through the long stricture areas or through each of the multiple areas of stricture. B, The flap is developed, taking care to use minimal dissection of the ureter to preserve its blood supply. In contrast to uncomplicated repairs, nephrostomy tube drainage is utilized routinely. A self-retaining, soft, inert internal ureteral stent is then placed and positioned proximally in the renal pelvis or lower infundibulum and distally in the bladder. The apex of the flap is then brought as far down as possible over the stent on the ureterotomy, and the flap is closed with interrupted or running absorbable suture. C, The distal aspect of the ureterotomy is left open to heal secondarily by ureteral regeneration. A few fine absorbable sutures may be loosely placed to keep the sides of the ureter in apposition to the stent.