Kidney infections

Acute pyelonephritis

Inflammation of renal parenchyma and renal pelvis

Typically fever, chills and costovertebral angle tenderness +/- LUTS Gram negative bacteria

E. coli*

Proteus

Klebsiella

Pseudomonas

Enterobacter

Citrobacter

Serratia

Enterococcus, S aureus and S epidermidis occasional GP orgs.

*E. coli expressing Type II p-fibriae responsible for 80% of cases Diagnosis

Urinalysis typically positive for nitrities and leucocytes

MSU > 10⁴ cfu/ml with pyuria suggestive (?arbitrary definition) – 20% have counts less than 10⁵

WBC casts

Elevated CRP and ESR

Imaging

Not indicated in acute uncomplicated pyelonephritis
Reserved for complicated cases or those not responding after
72 hrs

IVU Renal enlargement in 20% if done acutely – may be focal (lobar nephronia) appearing as a mass lesion Reduced nephrogram and delay secondary to cortical vasoconstriction

USS Excludes obstruction, identifies stones and gross focal changes

CT Excellent for focal changes and identification of gas and stones. Generally reserved for those failing to improve.

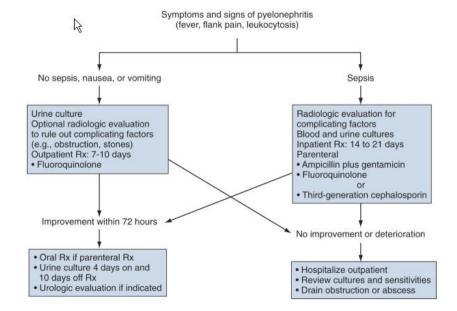

Management

Mild, outpatient PO TMP-SMX 14 days

*PO Ciprofloxacin 500mg bd 7 days

7 day course of cipro more effective and fewer side effects than 14 day course of TMP-SMX (Talan

2000).

Third generation cephalosporin cefpodoxime proxetil 200mg bid equivalent efficacy cf.

ciprofloxacin 500mg bid.

No adequately powered studies of penicillin/BLI vs.

fluoroquinolone or TMP-SMX

recommendation	n. (For parenteral thera	apy, see text.)					
Substance	Dosage	Duration	LE	GR	Author, year	Ref	Remarks
Ciprofloxacin	500 mg bid	7 days	lb	Α	Talan 2000	69	 a) Ciprofloxacin significantly more effective than cetriaxone/TMP-SMX and with trend towards less AE
CiproXR	1000 mg od	7-10 days	lb	Α	Talan 2004	70	 b) Efficacy and tolerance of extended release ciprofloxacin (ciproXR) 1000 mg od equivalent with 10-day conventional ciprofloxacin
Cefpodoxime*	200 mg bid	10 days	lb	В	Naber 2001	73	c) Clinically equivalent with ciprofloxacin 500 mg bid
Gatifloxacin	400 mg od	10 days	lb	Α	Naber 2004	71	d) Equivalent with ciprofloxacin 500 mg bid, not available in Europe
Levofloxacin	250 mg od	10 days	lb	Α	Richard 1998	72	e) Equivalent with ciprofloxacin 500 mg bid
Lomefloxacin	400 mg od	10 days	lb	В	Richard 1998	72	f) Study statistically underpowered
TMP-SMX	160/800 mg bid	14 days	lb	В	Stamm 1987	68	g) Only if uropathogen is known to be susceptible to TMP
					Talan 2004	70	

Mod/severe, I/P IVI, IVABx, antiemetics, painkillers 14-21days

IV Gent and ampicillin (7mg/kg; 1g qds)

IV Ceftriaxone 1-2g qds IV Ciprofloxacin 400mg bd

Pregnant IV Ceftriaxone 1-2g qds

IV Gent and ampicillin IV Tazocin 4.5mg tds IV Imipenem 500mg qds

Imaging for complicating factors

10-30% relapse rate after 14 days appropriate Rx – repeat MSU 4 days on and 10 days off Rx. Usually cured after further 2 week course.

Acute focal bacterial nephritis

Uncommon form of acute pyelonephritis

Similar presentation but more unwell

Often in diabetics and immunocompromised

Mass on USS

Wedge shaped area of poor perfusion on contrast enhanced scan

Management as for acute pyelonephritis

Emphysematous pyelonephritis

Rare severe necrotising infection of kidney; a/w mortality rates of 20-43% Usually in diabetics (70-90%), always in adults, often with a history of UUT obstruction

Classic triad of fever, loin pain and vomiting always seen; 50% palpable mass, occasionally with crepitation

E Coli is usually responsible – produces carbon dioxide from metabolism of sugars

Diagnosis

AXR shows gas in renal parenchyma in 85% cases (mottled vs. crescent), but CT investigation of choice

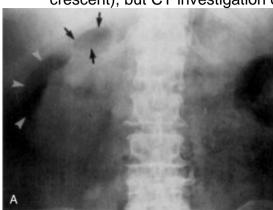

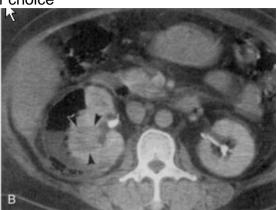

Classification

Divided into type 1 and type 2 based on CT findings:

Type 1 Generalised renal infection

Gross parenchymal destruction Small gas locules throughout kidney

Minimal fluid collection

~60% mortality

Type 2 Localised renal infection

Mild/moderate focal destruction Coalescence of gas focally

Air-fluid level ~20% mortality

Management

Resuscitation

Broad spectrum antibiotics

IV insulin sliding scale

Emergent nephrectomy (medical therapy alone a/w 60-80% mortality)

Renal abscess

Pus in the renal parenchyma

Organisms

(i) Gram-negative

Most common

Almost universally from ascending route

Two-thirds in association with stones or renal damage;

occasionally a/w reflux disease

Experimental and clinical data suggest haematogenous seeding by GNB rare, except in instances of complete collecting system obstruction

(ii) Gram-positive

Uncommon

Historically majority of renal abscesses were secondary to haematogenous seeding by staphylococci. Now rare, except for immunocompromised and IVDU

(iii) Mycobacteria

Very rare even in patients with genitourinary TB
Usually parenchymal scarring, wall thickening and calcification,
hydronephrosis and hydrocalcycosis
Isolated hydrocalycosis may be mistaken for renal abscess
however

Clinical features:

Fever, chills, rigor Malaise and lethargy Abdominal/flank pain Leucocytosis

Positive UTI (GNB only)

Diagnosis:

USS

Initially indistinct echopoor parenchymal SOL with varying degree of internal echoes

maturation into discreet lesion of variable echotexture with hyperechoic margin

Presence of air casts dense echo/shadow

CT

Renal enlargement

Discreet low attenuation mass with surrounding rim of higher attenuation (ring-sign)

Management:

Dependent on size

Small abscesses <= 3cm a/w resolution with prompt administration of appropriate ABx

Abscesses > 3cm suitable for percutaneous drainage.

Failure to respond to above should prompt a search for perinephric abscess

Surgery may be considered as primary surgery for abscesses > 5cm

Infected hydronephrosis/pyonephrosis

Definitions below from Campbells

Infected hydronephrosis – bacterial infection in hydronephrotic kidney Pyonephrosis – infected hydronephrosis with suppurative destruction of renal parenchyma a/w total or near total loss of renal function

Clinical presentation: severe sepsis, with fever, chills, rigors, abdominal pain, shock, leucocytosis. Dipstick may be negative in complete obstruction USS diagnosis of pyonephrosis dependent upon identification of internal echoes in dependent portion of kidney. Focal echopoor areas within parenchyma suggest destruction highly suggestive of pyonephrosis vs. infected hydronephrosis.

Management:

Antimicrobials and judicious drainage Percutaneous vs. endoscopic drainage

Perinephric abscess

Pus within Gerota's fascia [cf. paranephric abscess = outside Gerota's fascia] Routes of infection:

Kidney (60-80%)

ruptured cortical abscess (Staphylococcal seeding)

ruptured corticomedullary abscess (GNB)

ruptured calyx

pyonephrosis

calyceal diverticulum

staghorn

Haematogenous (10-30%)

Skin, mouth, lung infections

Infected perinephric haematoma

Paranephric space (10%)

Bowel (Crohns etc.)

Pancreas

Subphrenic/subhepatic abscess

Spine (Pott's etc.)

Clinical presentation

Insidious development of symptoms – 60% present > 14 days

Unexplained fever (absent in ~30%)

Nightsweats

Weight loss

Antalgic gait, flexion and enternal rotation with psoas iritation

Leucocytosis and pyuria in >75% cases

Multiple organisms = MSU and blood culture frequently miss organisms

Edelstein 1988 (therefore broad spectrum irrespective of results)

Diagnosis

AXR Normal in 40%

Loss of renal outline and/or psoas shadow

Scoliois in up to 50%

Rarely gas or air/fluid levels

USS Generally hypoechoic with debris (occasionally air)

Hyperechoic thick, irregular wall

CT Investigation of choice

Management

- (i) Appropriate antibiotics [NB. a number of reviews have shown that virtually all patients with acute pyelonephritis are rendered afebrile with 4 days of appropriate IV antibiotics (Thorley 1974, Fowler 1994) thus if patient continues to spike after 4 days needs CT to exclude parenchymal or perinephric abscess]
- (ii) Drainage (percutaneous or surgical)

Xanthogranulomatous pyelonephritis

Destruction of renal parenchyma with granulomatous infiltrates containing lipid-laden macrophages

Rare

Women > men

Adults > children

Peak incidence 40-60 yrs

Aetiology

Unknown

Nephrolithiasis in ~80%

Upper tract obstruction +/- stones in others (PUJO, VUR)

Increased risk in diabetes and immunocompromised

Presentation

Fever

Flank pain

Weight loss

Palpable mass

Occasionally fistula

Pathology

Macro

Hugely enlarged kidney with normal contour typical – occasionally focal

Lesion starts in PC system and invades into renal

parenchyma

Micro

Lipid-laden (foamy) macrophages (difficult to distinguish from CCRCC on microscopy, and especially difficult on frozen section)

Visible bacteria

Diagnosis

Blood investigations as for pyelonephritis

Positive urine cultures in 50-75%

Proteus > E. Coli

Positive renal tissue culture in >90%

Radiology

Classic triad in >50%

Unilateral renal enlargement

Non-function

Calculus

USS Hypoechoic centre and hyperechoic rim

CT Investigation of choice

Enlarged kidney with normal contour

Water-density central lesion (often with stone at centre)

surrounded by enhancing rim (differs from RCC)

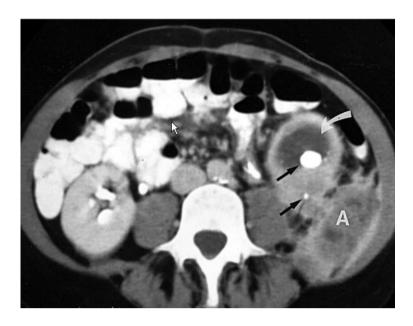

Management

Nephrectomy Rx of choice

Establishes diagnosis

Kidney often non-functioning

Removes infective focus

Antibiotics should be commenced ASAP and continued peri-operatively Partial nephrectomy may be an option for localised disease Conservative Mx reported but excluding malignancy difficult on Bx alone

Malakoplakia

= 'Soft plaque'

Originally described by Michaelis and Guttman in 1902

Chronic inflammatory condition affecting urinary tract believed to represent abnormal response to infection

Characterised by presence of lipid laden (foamy) macrophages containing pathognomonic Michaelis-Guttman bodies

Urinary tract involved in ~60% of cases (GIT, lung, skin and LNs also may be affected)

Rare

Female > males 4:1

Age > 50 yrs

Aetiology

Unknown

Coliform UTI (usually E. Coli) a consistent finding on MSU

~ 50% immunosuppressed or serious sytemic disease

Believed to represent a failure of macrophages to adequately phagocytose bacteria

Macrophages have reduced cGMP and increased alpha-1 antitrypsin Presentation

Usually patient has a history of recurrent coliform UTIs

Bladder irritative LUTS and haematuria
Ureter obstruction and haematuria

Kidney flank pain fever and mass

Abnormal mass on imaging

Rarely a/w renal vein thrombosis

Pathology

Soft yellow-brown plaques

Grow to form polypoid lesions

Micro Large histiocytes (vonHansellmann cells) containing basophilic inclusions (Michaelis-Guttman bodies – arrowed.

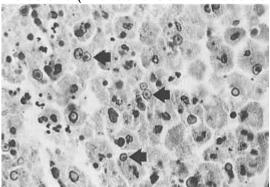

Diagnosis

Biopsy confirms diagnosis

Occasionally early disease a/w absence of MG bodies

IHC of histiocytes highly positive for alpha-1 AT which suggests diagnosis

Management

Chronic antibacterial prophylaxis

Rifampicin, doxyclycline and TMP especially good as have intracellular activity

Nephrectomy for symptomatic unilateral lesions

Overall mortality 15% (~20% for renal disease)

Chronic pyelonephritis

Common

25% of ESRF population

Aetiology controversial. Some believe that untreated chronic infection – vasoconstriction (TXA2) – ischaemia – atrophy, but most believe that chronic infection alone is not sufficient to damage renal parenchyma.

Damage may have occured in childhood with reflux of infected urine into kidney

Histology shows non-specific infiltrate of lymphocytes, plasma cells and occasionally PMNs.

Management – renal support and treatment of UTIs

Renal echinnococcus

Extremely rare

Larva from dog tapeworm – human gut – duodenum penetration – liver – lungs. 3% pass through lungs to systemic circulation to kidneys Typical renal hydatid cysts

Single in 95% of cases; bilateral in 5%

Slow growth - 1cm/yr

Triple epthelium – outer fibroblasts, middle capsule layer, inner germinal layer (producing more larva known as scoleces in daughter cysts) Daughter cysts detach from germinal layer to float freely within main cyst

Vague back pain, mass and haematuria

Predilection for seeding in renal poles

Diagnosis

<50% eosinophilia

Immunology variously reliable

Daughter cysts in urine diagnostic but usually not present

Management

Surgical

Avoid rupture - risk of anaphylaxis

Pretreat with mebendazole/albendazole

? inject scolicidal agent prior to removal

Mebendazole/albendazole unreliable as medical Rx alone